DEVELOPING SINUSES

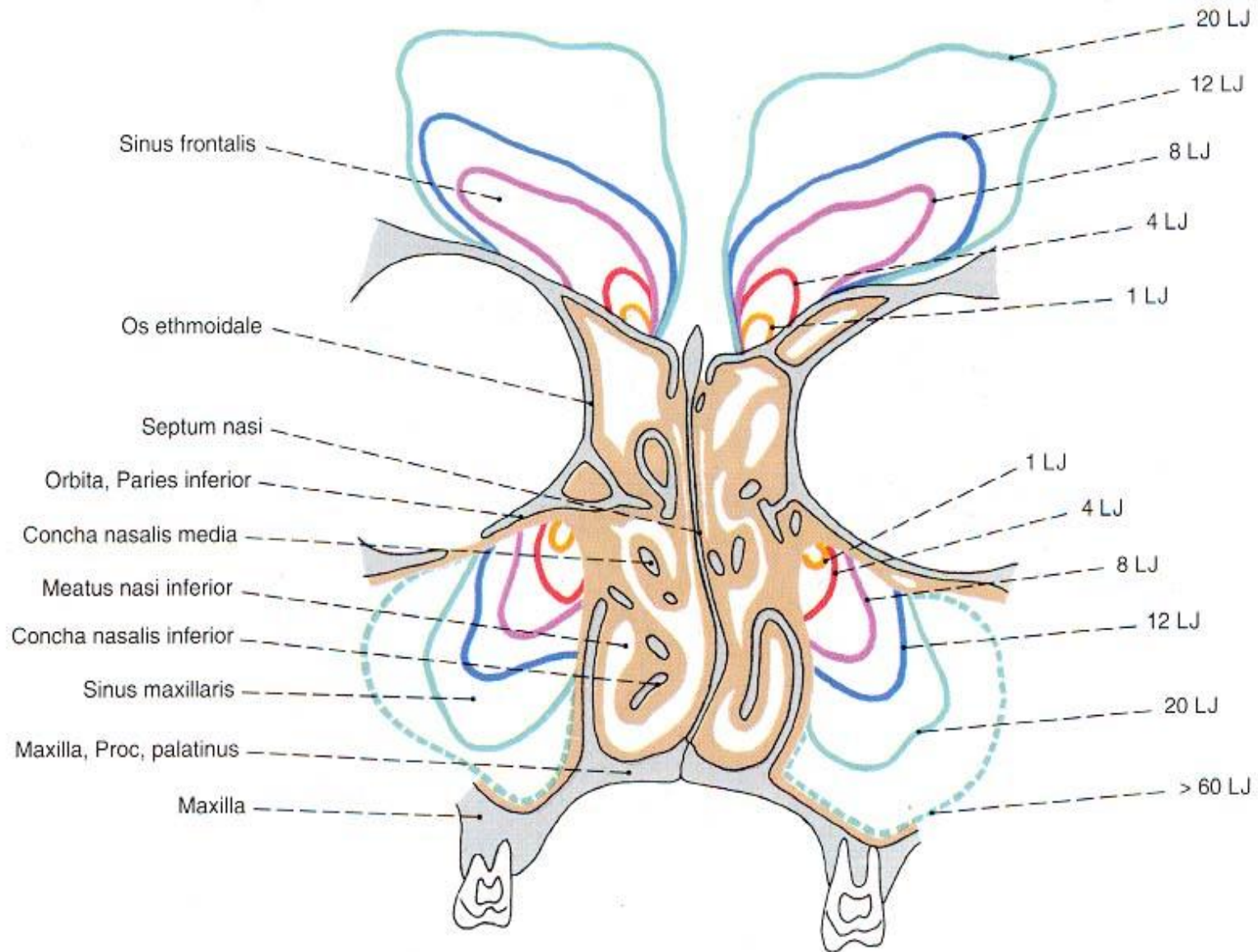

DEVELOPMENT OF THE NOSE

*Just for
information*



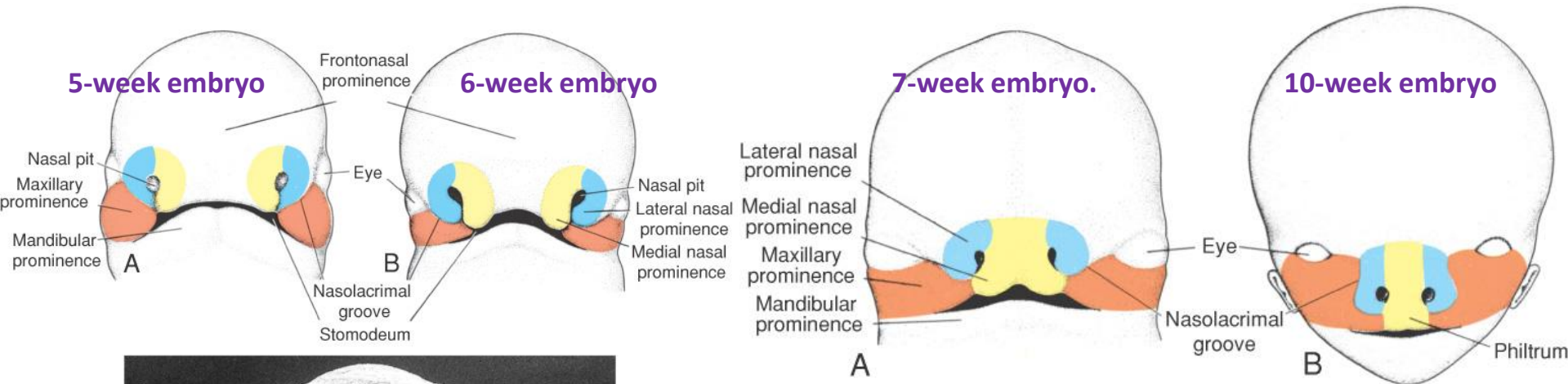

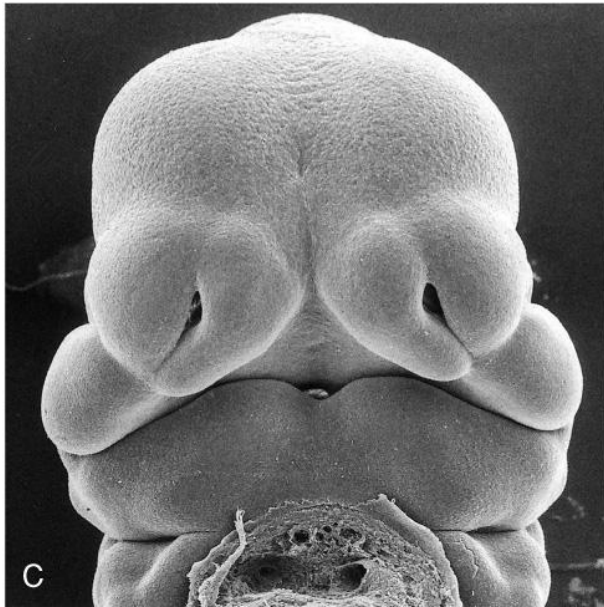

The nasal prominences are gradually separated from the maxillary prominence by deep furrows.
C. Scanning electron micrograph of a mouse embryo at a stage similar to that of B.



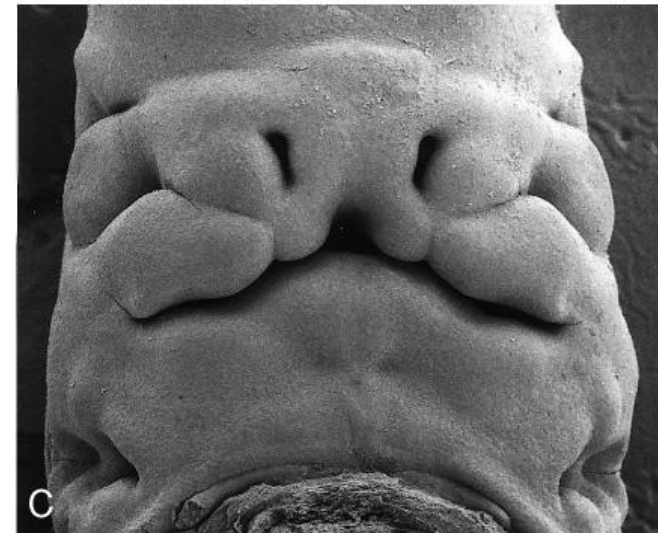

Maxillary prominences have fused with the medial nasal prominences. C. Scanning electron micrograph of a human embryo at a stage similar to that of A.

DEVELOPMENT OF THE NASAL CAVITIES AND THE HARD PALATE

*Just for
information*

As the secondary palate is formed, the nasal septum grows inferiorly toward it.

The nasal septum and the two palatine shelves unite to form separate right and left nasal chambers, an oral cavity, and the definitive choanae.



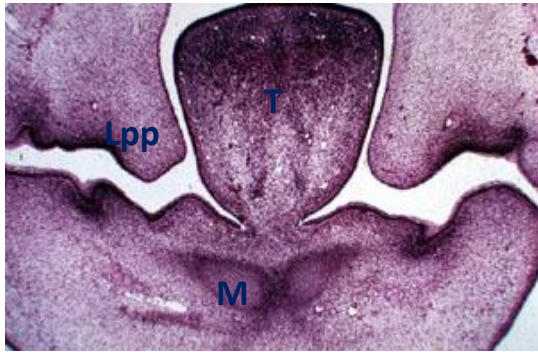

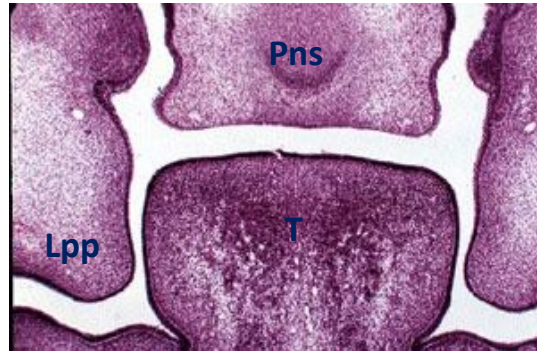

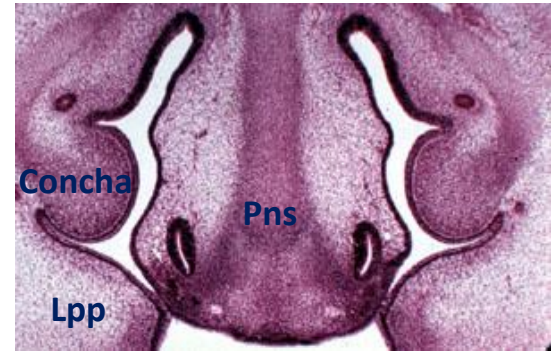

The tongue occupies the center of the stomodeum. The lateral palatine processes (palatal shelves) are located at the lateral borders of the tongue. The Meckel's cartilage, providing a template for the development of the mandible, is located at the base of the tongue. The primitive nasal septum descends.



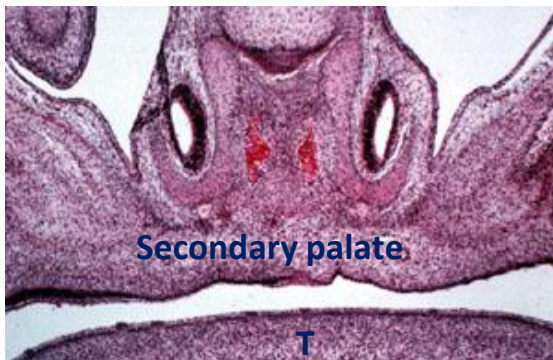

By fusion the palate separates the nasal cavity from the oral cavity. Observe the fetal hyaline cartilage and the areas of intramembranous bone formation within the nasal septum which divides the nasal cavity into left and right chambers.

